## **ORIGINAL ARTICLE**

# Evaluation of Functional Results of Type C Distal Humeral Fractures by Fixation with Precontoured Locking Parallel Plates

FAISAL MUSHTAQ, MUHAMMAD RASHID, IMRAN GHANI, MUHAMMAD SALEEM

<sup>1</sup>Associate Professor of Orthopedic Surgery, <sup>2</sup>Assistant Professor of Orthopedic Surgery Allama Iqbal Medical College/Jinnah Hospital, Lahore. <sup>3</sup>Assistant Professor of Orthopedic Surgery Sargodha Medical College/D.H. Q Teaching Hospital, Sargodha. <sup>4</sup>Senior Registrar, Sir Ganga Ram Hospital, Lahore. Correspondence address: Dr. Faisal Mushtag email drfaisalmushtag@hotmail.com

## ABSTRACT

Objective: To determine the functional results of type C fractures (AO Classification) of the distal humerus in adults by the parallel platting system

**Methods:** This Prospective Study was conducted from Sep 2012 to April 2015. A total of thirty two patients were included in the study who presented in Accident and Emergency department after trauma around elbow joint with type C distal humerus fractures. They were treated by parallel plates along both sides of distal humerus at 180°. Patients were followed for 2 weeks, 1 month, 2months, 3 months, 6 months and 1 year. They were evaluated for union, movements and functional outcome at elbow joint according to the Mayo Scoring system and also for any complication and disability by Disability of Arm, Shoulder and Hand (DASH) score.

**Results:** The functional results were evaluated in terms of Mayo Elbow Performance score (MEPS) and Disability of Arm, Shoulder and Hand (DASH) score., the mean MEPS after one year was 89±3.5 and DASH score was 25±3.7. The range of movements improved within first 3 months. Mean elbow flexion was 115±10° and extension was 10±5.

**Conclusion:** Parallel plating system provide better stability in all the distal humeral intraarticular fractures especially in the old age patients when used with locking screws. Early range of movements are started leading to better results.

Key Words : Parallel Platting, Humeral Fractures

## INTRODUCTION

Intraarticular fractures of distal humerus provide a challenging situation to the Orthopaedic surgeons. Among all the elbow injuries the fractures of distal humerus are 30% and about 2-6% of overall fractures. Mostly the fractures in the young age is due to a severe traumaparticularly after road traffic accident while by only a trivial trauma in elderly. This is essential to achieve the anatomical reduction of the fracture so that the congruity of the articular surface is restored. This would directly affect the functional outcome as far as the range of movements of elbow are concerned<sup>1</sup>.Success in treating such fragtures depend upon the understanding the geometry of fractures and stable fixation<sup>2</sup>.

There is continuous process of evolution and improvements in the reconstructive techniques and implants used for fixation of these fractures. The stability of fixation in the parallel platting system can be enhanced by putting screws through all the holes particularly in the distal segment , engaging as many fragments as possible , long screws and interdigitation with the opposite screws creating a fixed single unit <sup>3</sup>.Parallel plates give more stability against the axial and torsional forces during the movements of elbow joint <sup>4,5,6</sup>. Moreover parallel plate system offer better stability in the osteoporotic bones when the bone mineral density is less than 420 mg/cm3 as compared to the other method of fixation <sup>7</sup>.

## METHODS

The prospective study included thirty two patients who presented in the accident and emergency department of Jinnah Hospital Lahore between Sep 2012 and Apr 2015

#### Inclusion Criteria

All the patients between 20-60 years of age with closed intraarticular type 3 fractures according to AO Classification.

### **Exclusion Criteria**

Open Fractures

Previous Deformity

Associated injuries around elbow including fracture of radial head.

All the patients were investigated, especially two orthognal radiographs and 3-D reconstruction CT Scan of elbow joint were obtained. Consent for surgical intervention under general anaesthesia was taken. Patient and his attendants were informed about the surgical procedure.

Patients were positioned in lateral decubitus position with the arm rested on a support. Tourniquet was inflated. A midline posterior incision with a curve around the olecrenon was made. A Chevron (V - shaped) osteotomy was made with tip of V 2 cm distal to the tip of olecranon. Ulnar nerve located and protected by a sling. Fracture pieces were aligned and fixed with the help of K wires and partially threaded 3.5mm cancellous screws. Two precontoured locking plates applied along both columns (lateral and medial) of the distal humerus with interdigitation of the screws from opposite sides to increase the stability.

Olecranon osteotomy was fixed with the help of Tension Band Wirring (TBW). Movements of elbow were checked . Ulnar nerve was transposed anteriorly. Wound closed in two layers with suction drain inside. Plaster of Parris back slab applied and the tourniquet was released. Drain was removed after 24 hours.

The movements were started just after the removal of stitches after 2 weeks. Strong analgesia was given. Active movements around the elbow joint encouraged.

Follow up was performed regularly after monthly interval for 3 months, than at 6 months and than at 12 months for range of movements, any limitation of movements, sign of infection and any disability.

## RESULTS

Thirty two patients were included in this study. Among 32 patients, 23 patients (72%) were male and 9 patients (28%) were females (M:F 3:1). The age of the patients ranged between 20 - 55 years ( mean 40 years). Twenty Six patients (81%) presented after Road traffic Injury and Six patients (18%) presented after fall. Twenty two patients (68%) suffered injury to right elbow and ten patients (31%) got injury to left elbow. All the patients presented in the Accident and Emergency Department of Jinnah Hospital on the same day of injury. There were four patients (12.5%) suffering from additional injuries like femur and tibia fractures. All the patients were suffering from type C fracture with supracondylar and intra condylar extension according to AO classification.

The duration of surgery was 120-160 minutes (average 140 min). Three patients (9%) developed superficial infection at the operated site that was settled with antibiotics. Two patients (6%) developed radiating pain on the ulnar aspect of forearm and hand due to ulnar nerve irritation that responded well to analgesics. No complications associated with the olecranon osteotomies were encountered .The range of movements increased gradually from 2 weeks postoperatively till 3 months.

Mean elbow flexion was  $115\pm10^{\circ}$  and extension was  $10\pm5^{\circ}$ . There was a lag of  $10-15^{\circ}$  of extension at the final follow up after one year. The Mayo Elbow Performance Score (Table 1) gradually improved 2 weeks postoperatively (6±1.5) to 12 months later (89±3.5). The Mayo score was excellent in 19 patients and good in 13 patients.

The disability gradually improved and the DASH index (Disability of Arm, Shoulder and Hand) decreased gradually within one year of follow up to 35±3.7

Pain Intensity		Motion		Stability		Function	
	points		points		points		points
Mild	30	Range of movements more than 100 <sup>0</sup>	20	Stable	10	Can comb hair	5
Moderate	15	Range of movements between 50° to 100°	15	Moderate instability	05	Can eat	points for each functio
Severe	0	Range of movements below 50 <sup>0</sup> degrees	05	Grossly Unstable	0	Manage hygiene	
					Can wear shirt Can put on shoes	n	

#### Table 1: Mayo Elbow Performance Score

## **ORIGINAL ARTICLE**

Total Points	Grading			
> 90	Excellent			
75-89	Good			
60-74	Fair			
< 60	Poor			

## DISCUSSION

According to the two column theory, the distal humerus is divided into a lateral and a medial column<sup>8</sup>. This is essential to restore the integrity of two columns by putting two plates on both sides<sup>9</sup>. This will restore the congruity of the joint and articular surface and give a stable fixation that will lead to the good functional results<sup>10</sup>. All these objectives can be achieved by criteria of O'Driscoll that were laid down in 2005<sup>15</sup>.

- 1. Put screws through all the holes of the plate
- 2. All the screws have a purchase in the distal fragments in the far cortex.
- 3. As many screws as possible should be placed in the distal fragments.
- 4. All the screws must have maximum length possible.
- 5. As many fragments as possible must be engaged by each screw.
- 6. The screws from one side should interdigitate and lock with the screws from the opposite side so that a fixed angled structure is developed to provide better stability.
- 7. Applicatiion of plates must achieve compression at the supracondylar level.

8. The plates are strong enough to withstand the forces that lead to implant failure and to prevent the chances of non union at the supracondylar level.

There are studies in which other platting systems like Y plates, perpendicular plates and different modes of treatments were adopted but that did not give excellent stability. The success depends upon early range of movements <sup>12,13,14</sup>. The patients are forced to do early movements even under strong analgesia. Non steroidal anti inflammatory drugs are given for at least 4 weeks. This will not only decrease the pain to enhance early movements but also decrease the rate of hetrotopic ossification that range from 4-49%. Hetrotopic ossification is more common in highly comminuted fractures. However different comparative studies between parallel platting and the orthogonal platting around the distal humerus confirm the superiority of parallel platting system as far as stability is concerned <sup>15</sup>.

#### **Table 3:** Functional Improvement

Time	Average Mayo	Average Dash		
	Performance	Score		
	Score			
2 Weeks	6	150		
1month	30	100		
2 months	60	70		
3 months	75	32		
6 months	85	27		
1 year	90	25		

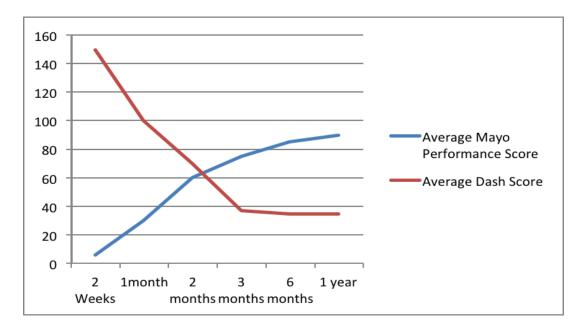

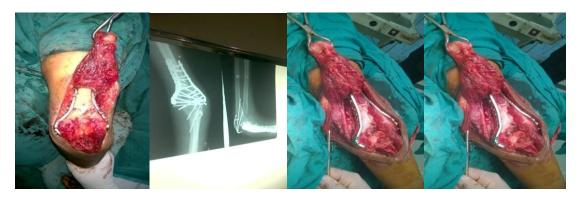

Table 1.2: Comparison of various studies for parallel plate system	Λ
--	---

Author	Sample size	Follow up months	Union	ROM	MEPS	DASH	Complication
Athwal et al <sup>16</sup>	32	27	100%	97 <sup>0</sup>	82	24	53%
Theivendran et al <sup>17</sup>	16	35	100%	103 <sup>0</sup>	72.3	46.1	12.5%
Sanjev et al <sup>18</sup>	32	12	100%	116 <sup>0</sup>	96.32	31.42	19.0%
Atalar et al19	31	28	100%	90.2 <sup>0</sup>	86.1	7.6	29.0%
Present Study	32	12	100%	115 <sup>0</sup>	89	25	10%

Postoperative 3 months are very important as far as functional results are concerned and aggressive physiotherapy is the solution for good range of movements.

Postoperatively the first 3 months are very important. Maximum gain in the good functional achieved outcome is by an aggressive physiotherapy protocol. In all the studies, the range of movements improved marvelously when early postoperative movements were started. Patients were made realized by counselling the importance of early range of movements and its impact upon the functional status of the limb in the future. Although there was improvement clinically after 3 months but at very slow pace and it did not matter statistically (p value more than 0.001).

In parallel platting system, the intergigitation of the screws from opposite side give a more strong stability than any other method of fixation so that there are less chances of implant failure and this allow early range of motion.

A comparison between our study and the other studies is mentioned in the table1.2. All the studies showed 100% union rate.

# CONCLUSION

Parallel platting system in the distal humeral intra articular fractures is an excellent method of fixation that gives an advantage of more stable fixation over other techniques. Although there is no difference between union rate but functional outcomes are better because of early movements.

## REFERENCES

- Korner J, Lill H, Müller LP, Rommens PM, Schneider E, Linke B. The LCP-concept in the operative treatment of distal humerus fractures-biological, biomechanical and surgical aspects. Injury. 2003;34(Suppl 2):B20–30.
- 2. Jun- G M, Ji H L Clinics in Shoulder and Elbow vol.18, No.2, June, 2015 :105-111
- 3. Pollock JW, Faber KJ, Athwal GS. Distal Humerus Fractures. Orthop Clin North Am. 2008;39(2):187–200.
- Sanchez-Sotelo J, Torchia ME, O'Driscoll SW. Complex distal humeral fractures: Internal fixation with a principle-based parallel-plate technique. J Bone Joint Surg Am. 2007;89(5):961–69.
- Ilyas AM, Jupiter JB. Treatment of Distal Humerus Fractures. Acta Chir Orthop Traumatol Cech.2008;75(1):6–15. Arnander MW, Reeves A, MacLeod IA, et al (2008) A biomechanical comparison of plate configuration in distal humerus fractures. J Orthop Trauma; 22(5):332–336.
- Korner J, Diederichs G, Arzdorf M, et al (2004) A biomechanical evaluation of methods of distal humerus fracture fixation using locking compression plates versus conventional reconstruction plates. J Orthop Trauma; 18(5):286–293.
- 7. Schuster I, Korner J, Arzdorf M, et al. Mechanical comparison in cadever specimens

of three different 90-degree double-plate osteosyntheses for simulated C2-type distal humerus fractures with varying bone densities. J Orthop Trauma. 2008;22:113-20.

- Doğramaci Y, Esen E, Kürklü M, Lirici Y, Atahan AO, Kömürcü M. Double plate osteosynthesis provides better biomechanical stabilization than double tension band technique in distal humerus fractures.Eklem Hastalik Cerrahisi. 2010;21:44–49.
- Schwartz A, Oka R, Odell T, Mahar A. Biomechanical comparison of two different periarticular plating systems for stabilization of complex distal humerus fractures. Clin Biomech (Bristol, Avon) 2006;21:950–955.
- **10.** Penzkofer R, Hungerer S, Wipf F, von Oldenburg G, Augat P. Anatomical plate configuration affects mechanical performance in distal humerus fractures. Clin Biomech (Bristol, Avon) 2010;25:972–978.
- Schwartz A, Oka R, Odell T, et al (2006) Biomechanical comparison of two different periarticular plating systems for stabilization of complex distal humerus fractures. Clin Biomech (Bristol, Avon); 21(9):950–955
- 12. Flinkkilä T, Toimela J, Sirniö K, Leppilahti J. Results of parallel plate fixation of comminuted intra-articular distal humeral fractures. J Shoulder Elbow Surg. 2014;23(5):701–07.
- 13. Douglas K, Cannada LK, Archer KR, Dean DB, Lee S, Obremskey W. Incidence and risk

factors of heterotopic ossification following major elbow trauma. Orthopedics. 2012;35:815–822.

- Jacobson SR, Glisson RR, Urbaniak JR (1997) Comparison of distal humerus fracture fixation: a biomechanical study. J South Orthop Assoc; 6(4):241–249.
- 15. O'Driscoll SW (2005) Optimizing stability in distal humeral fracture fixation. J Shoulder Elbow Surg; 4(1 Suppl S):186S–194S.
- Athwal GS, Hoxie SC, Rispoli DM, Steinmann SP. Precontoured parallel plate fixation of AO/OTA type c distal humerus fracture. J Orthop Trauma. 2009;23(8):575–80.
- 17. Theivendran K, Duggan PJ, Deshmukh SC. Surgical treatment of complex distal humeral fractures: functional outcome after internal fixation using precontoured anatomic plates. J Shoulder Elbow Surg.2010;19(4):524–32.
- Kumar S, Singh S, Kumar D, Kumar N, Verma R (2015). Intercondylar Humerus Fracture-Parallel Plating and Its Results J Clin Diagn Res. 2015 Jan;9(1):RC01-4. doi: 10.7860/JCDR/2014/12137.5479. Epub 2015 Jan 1
- 19. Atalar AC, Demirhan M, Salduz A, Kiliçoğlu O, Seyahi A. [Functional results of the parallelplate technique for complex distal humerus fractures] Acta Orthop Traumatol Turc. 2009;43(1):21–27.